# SMC 내시경 퀴즈 60회

성균관대학교 의과대학 내과 이준행

# Q60-1. 위식도접합부 직상방. 소견과 진단은?



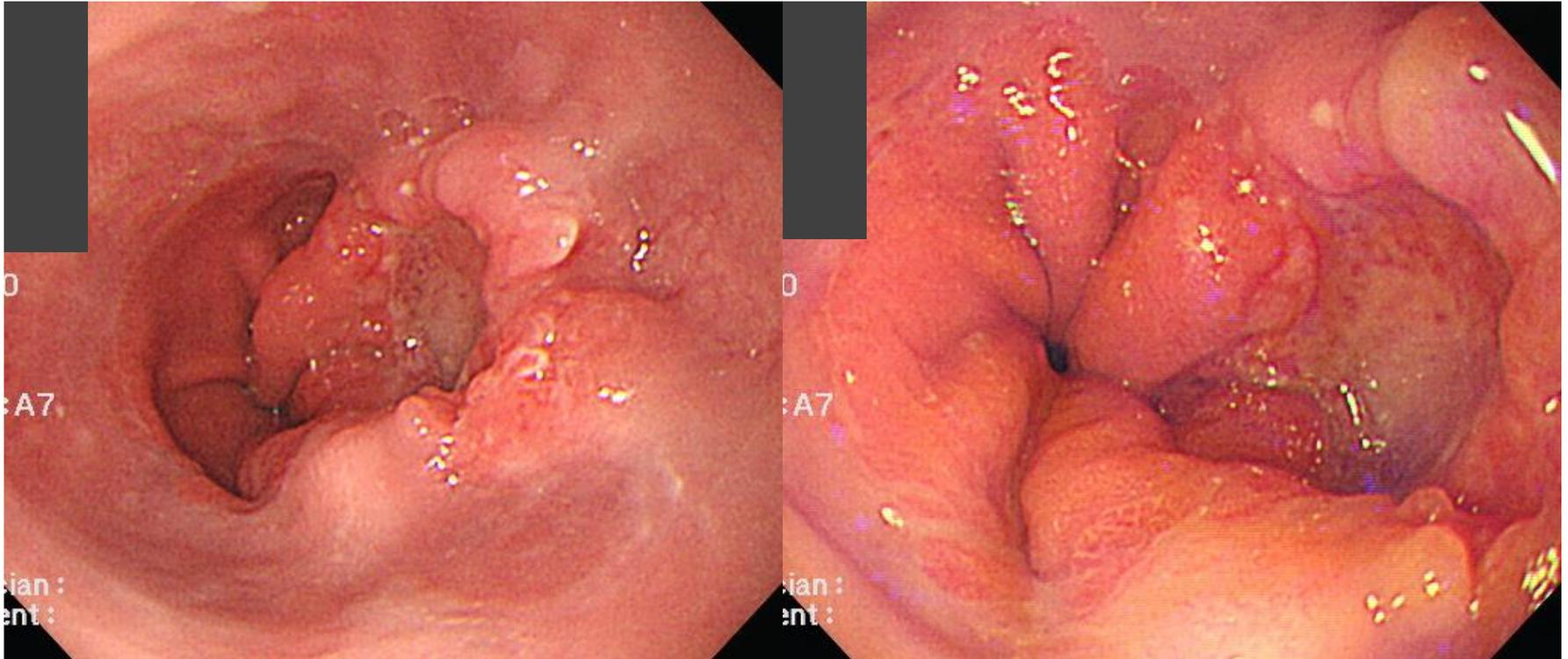

# Q60-2. 소견과 진단은?

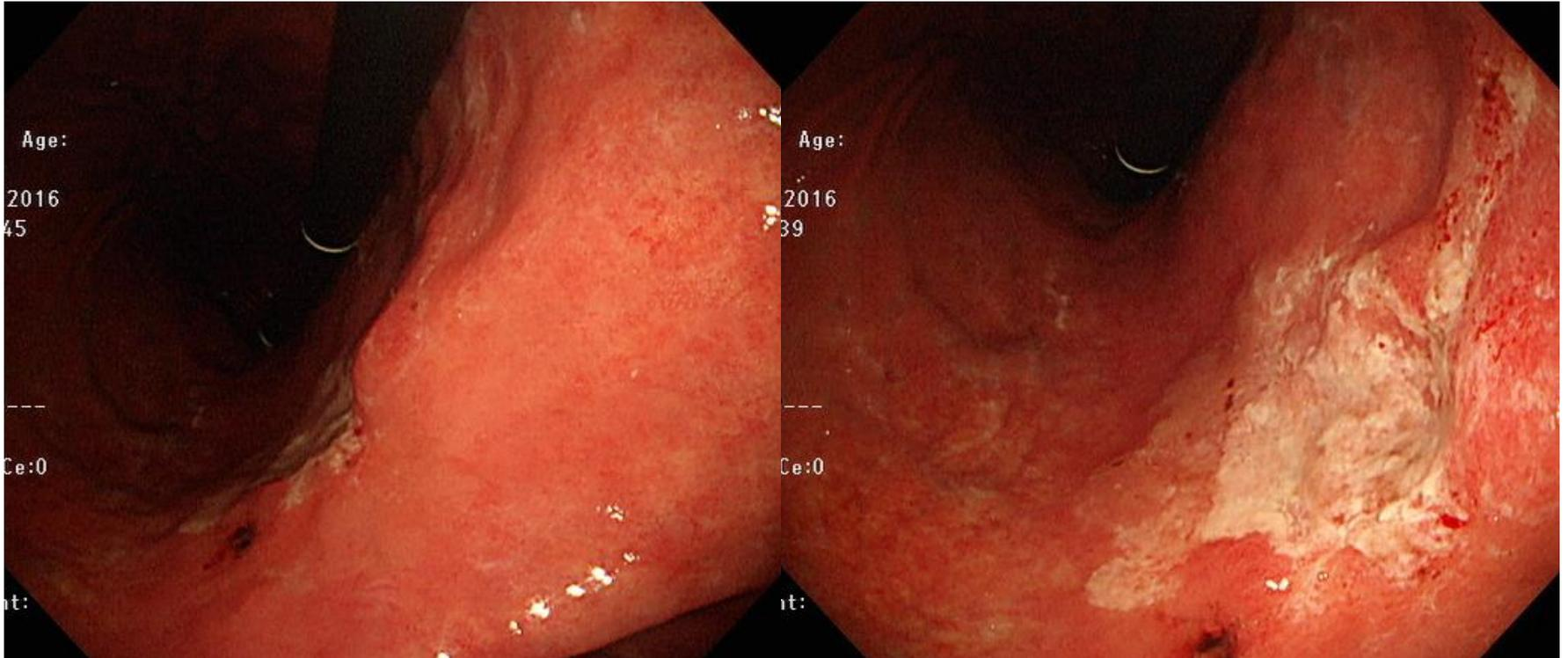

# Q60-3a. F/59. 체중감소

- PMHx: none
- CBC : CA 19-9 : **261.81** U/ml (0-37)
- Serum albumin : 3.1 g/dl (3.5-5.2)
- Stool examination (-)
- Outside examination : EGD (-), Colonoscopy (-)
- APCT: Multiple enlarged mesenteric lymph nodes in upper abdomen and diffuse wall thickening of jejunum and duodenum 3rd portion



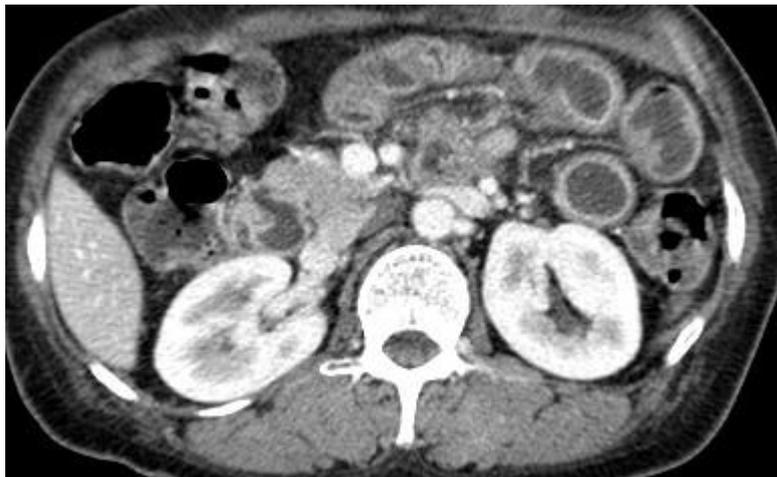

**Q60-3b. Push enteroscopy입니다. 소견과 진단은?**

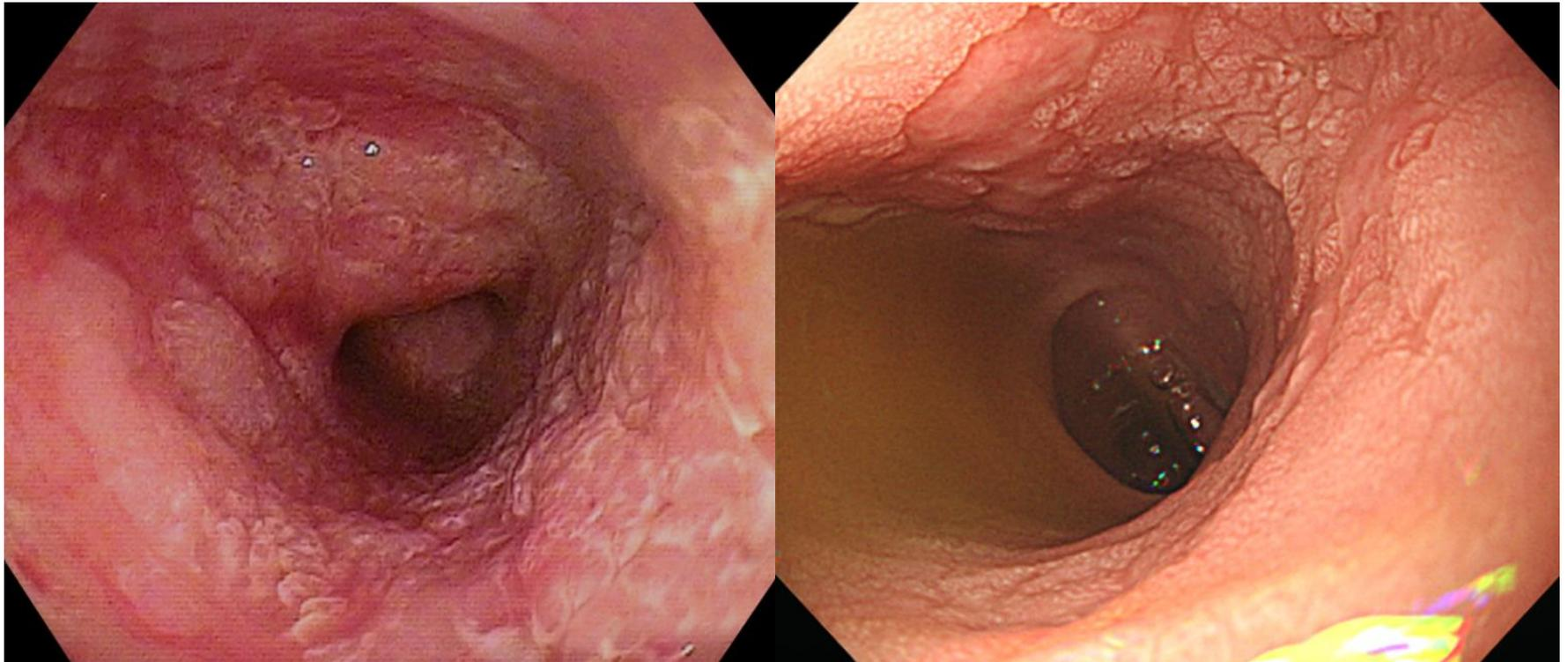

# Q60-4. Anal pain and bleeding during defecation. 소견과 진단은?



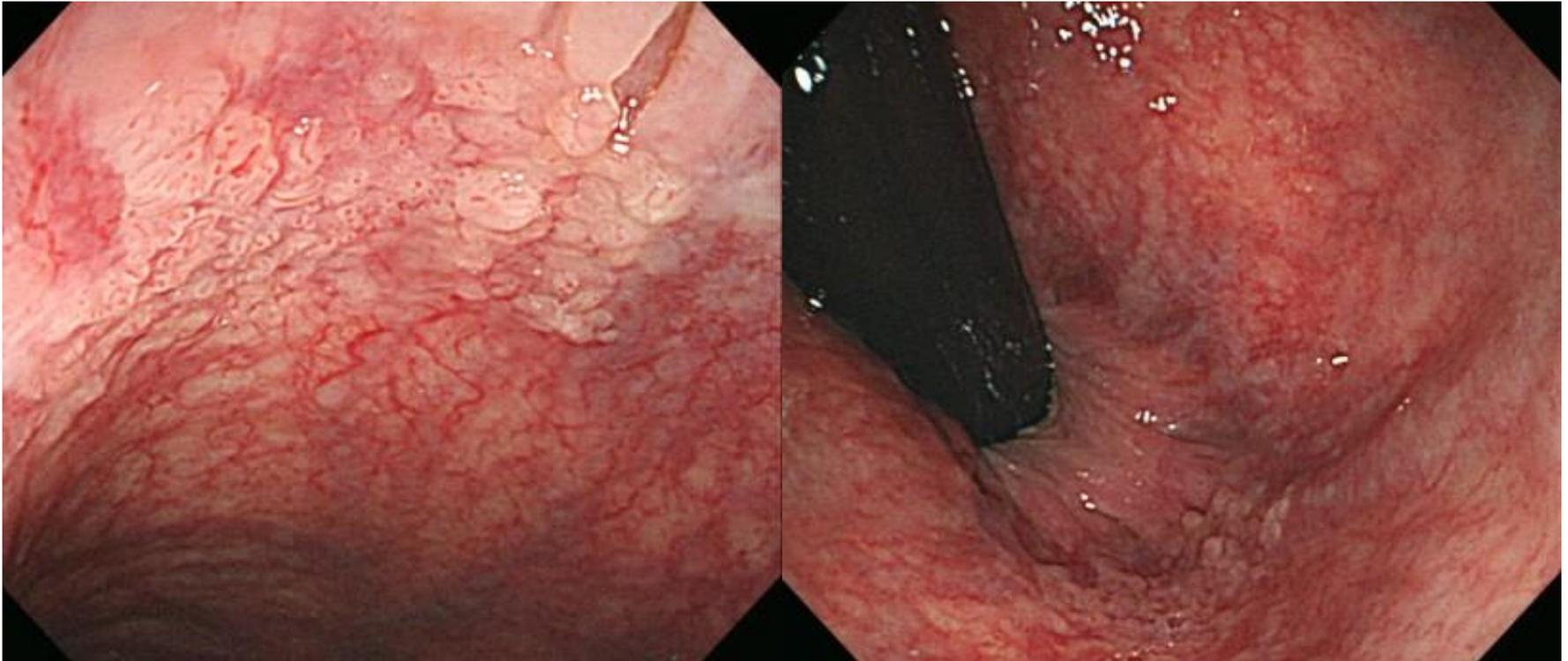

**Q60-5. Anal pain & rectal bleeding.  
History of anal fistula. 소견과 진단은?**





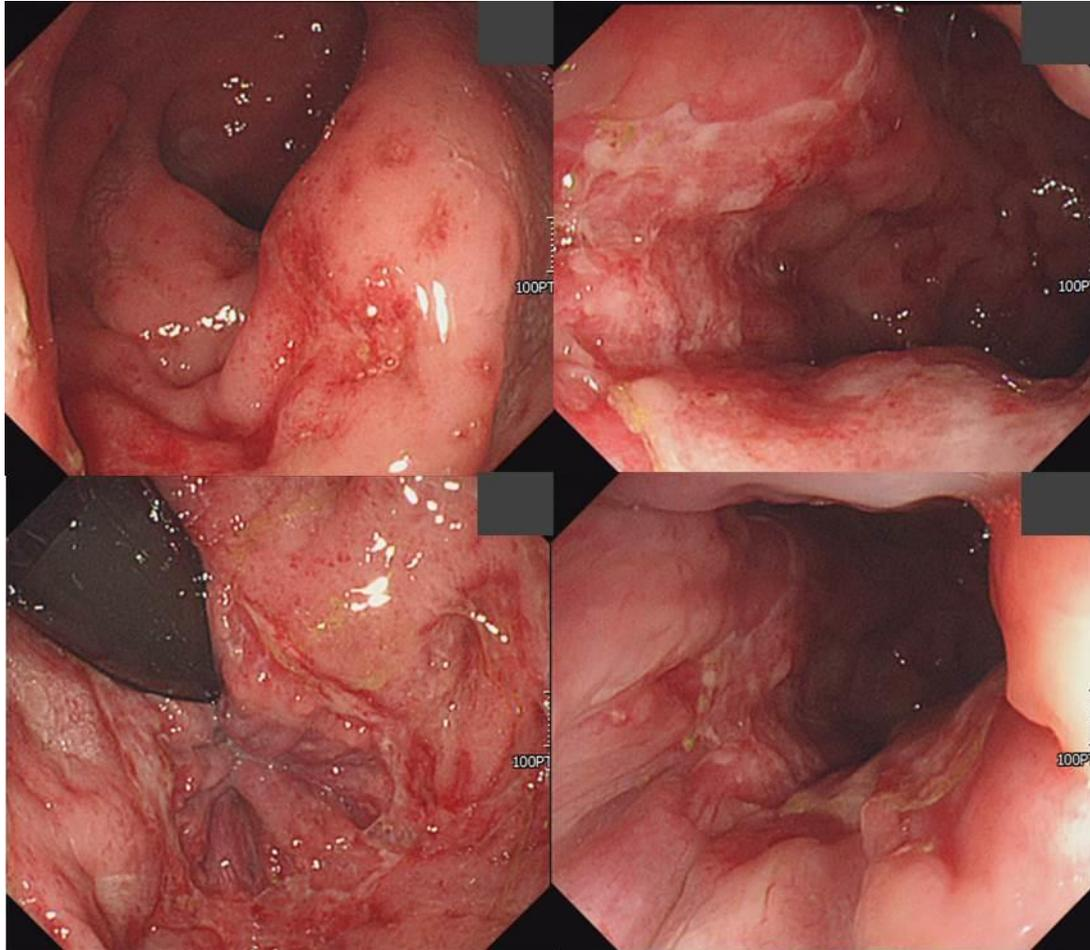

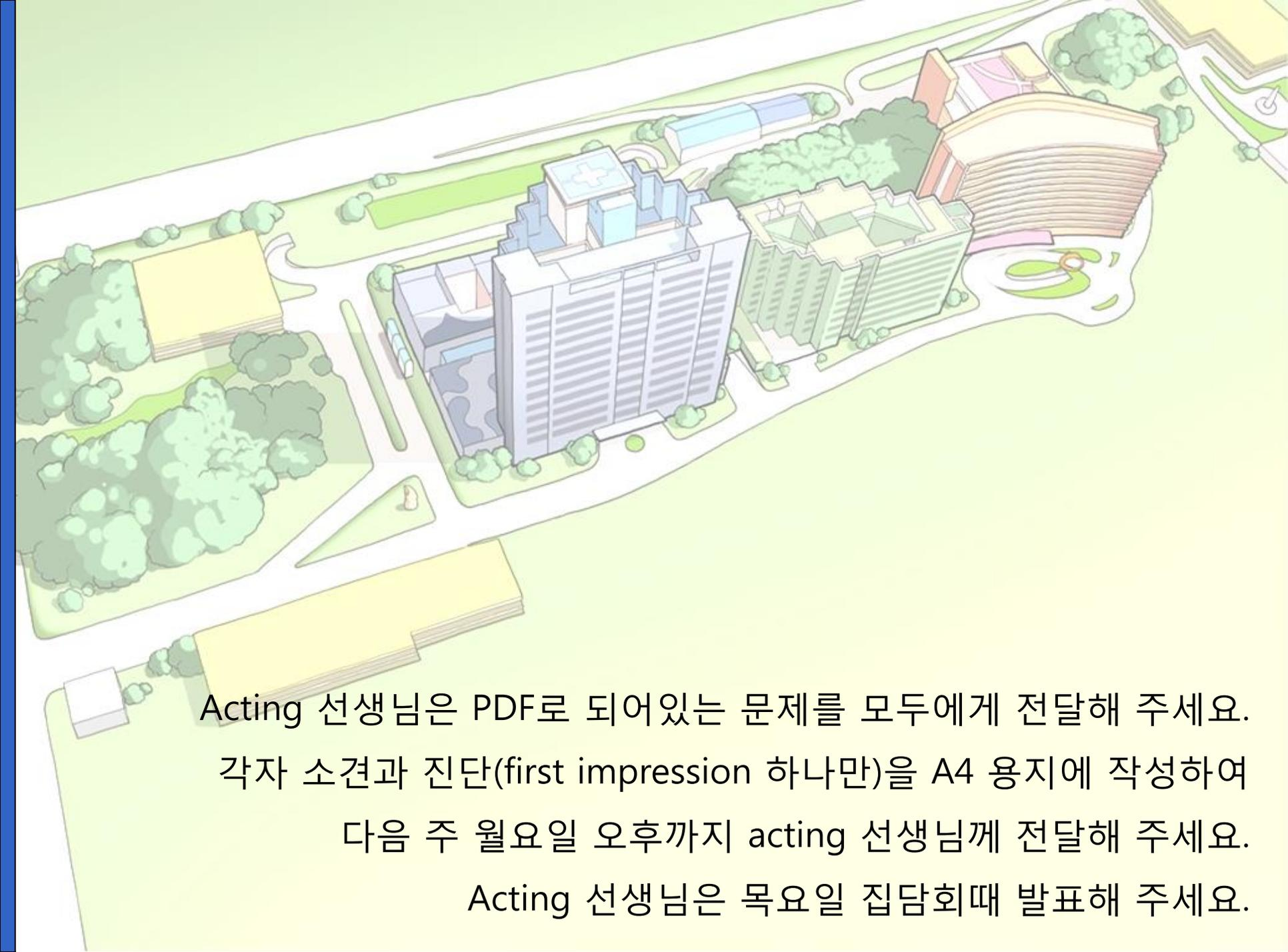

Acting 선생님은 PDF로 되어있는 문제를 모두에게 전달해 주세요.  
각자 소견과 진단(first impression 하나만)을 A4 용지에 작성하여  
다음 주 월요일 오후까지 acting 선생님께 전달해 주세요.  
Acting 선생님은 목요일 집담회때 발표해 주세요.